

## A Case of Cutaneous Meningioma in the Rudimentary Meningocele

Junichiro OCHIAI<sup>1)</sup>, Satoshi YAMAGUCHI<sup>1,\*</sup>, Masaaki TAKEDA<sup>1)</sup>,  
Rupendra Bahadur ADHIKARI<sup>1)</sup>, Manish KOLAKSHYAPATI<sup>1)</sup>, Vega KARLOWEE<sup>1)</sup>,  
Kazuhiko SUGIYAMA<sup>2)</sup> and Kaoru KURISU<sup>1)</sup>

1) Department of Neurosurgery, Institute of Biomedical and Health Sciences, Hiroshima University,  
Hiroshima, Japan

2) Department of Oncology and Clinical Oncology Program, Hiroshima University Hospital, Hiroshima,  
Japan

### ABSTRACT

We report a rare case of neonatal cutaneous meningioma derived from a rudimentary meningocele. This neonate had a congenital skin-covered hump in the thoracolumbar region. Computed tomography showed bifid laminae of T12 and L1 underneath the mass lesion. Magnetic resonance images showed the mass to have no cerebrospinal fluid space and that it had a stalk connecting to the spinal canal. Split cord malformation was also observed under the bifid laminae. Because of the increasing size of the lump and cosmetic reasons, the parents opted for surgical treatment. We operated on the patient 9 months after birth. Operative findings showed that the cutaneous mass was connected to intraspinal contents by a vascular stalk and it was totally removed. The split spinal cord was untouched. The histopathological findings of the mass showed components of meningioma with a collagenous matrix. We concluded that this patient had a meningioma derived from rudimentary meningocele.

*Key words: Cutaneous meningioma, Rudimentary meningocele, Spine*

Rudimentary meningocele is a rare congenital anomaly found along the midline in the head and back of neonates. It is considered to be an abortive type of meningocele as the skin mass has only a cluster of meningeal cells without space for the cerebrospinal fluid<sup>2)</sup>. In some instances, components of meningioma are found in the skin mass of rudimentary meningoceles<sup>5)</sup>. It is unclear whether or not this meningioma behaves like a growing neoplasm. We report a case of cutaneous meningioma in the rudimentary meningocele with discussions of nomenclature and neoplastic significance of this clinical entity.

### CASE REPORT

This neonate presented with a congenital mass lesion in the thoracolumbar region. As the mass was covered by the skin and he had no apparent neurological deficit, the parents opted for a wait and see policy. Neither developmental disorder nor neurological deficit was evident thereafter.

Nine months after birth, the parents wished for surgical removal of the cutaneous mass because of a gradual increase in size of the mass and for cos-

metic reasons (Fig. 1). Both T1- and T2-weighted sagittal magnetic resonance (MR) images revealed a low signal intensity mass lesion at L1 level. There was a stalk extending from the mass to the spinal canal and split cord malformation at T12-L1 level. However, the relationship between the mass lesion and the anomalous spinal cord was unclear (Fig. 2, A-C). Computed tomography showed bifid laminae of T12 and L1 beneath the mass lesion (Fig. 2D). The patient was placed in a prone posi-



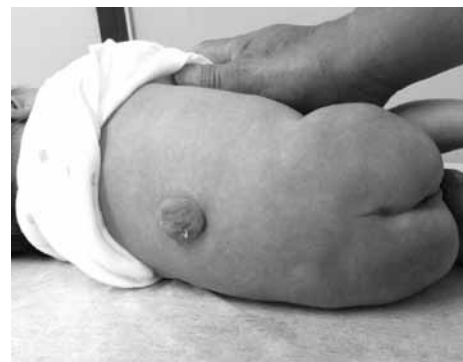

**Fig. 1.** Appearance of the cutaneous nodule in the thoracolumbar region.

\*Corresponding author: Satoshi Yamaguchi, Department of Neurosurgery, Institute of Biomedical and Health Sciences, Hiroshima University, 1-2-3 Kasumi, Minami-ku, Hiroshima 734-8551, Japan  
Tel: +81-82-257-5227, Fax: +81-82-257-5229, E-mail: satoya@hiroshima-u.ac.jp



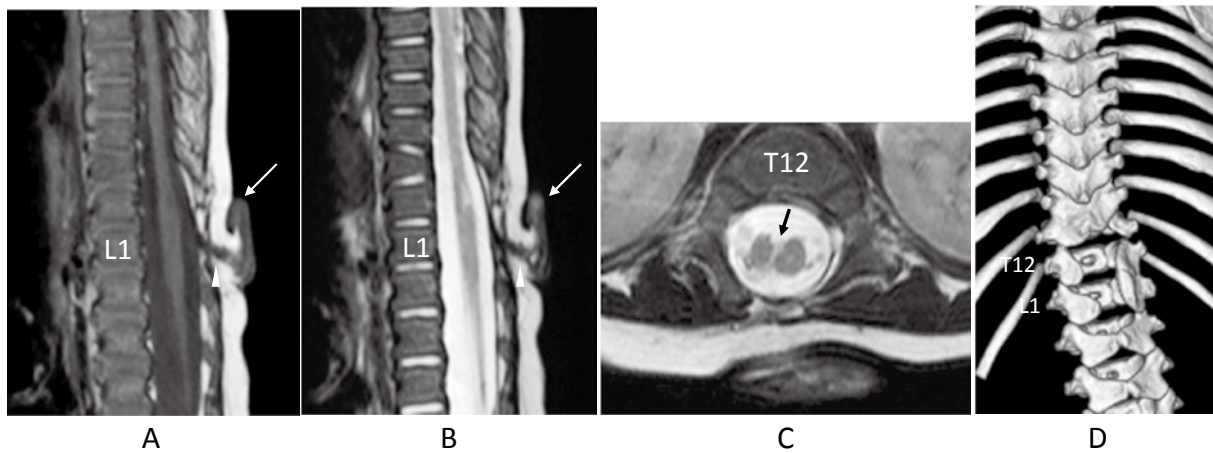

**Fig. 2**

A & B: Both T1- (A) and T2-weighted (B) sagittal magnetic resonance (MR) images showing a low signal intensity mass lesion (white arrows) at L1 level. There was a stalk (arrow heads) extending from the mass to the spinal canal.  
 C: Split cord malformation was observed at T12-L1 level.  
 D: Computed tomography showed bifid laminae of T12 and L1 beneath the mass lesion.



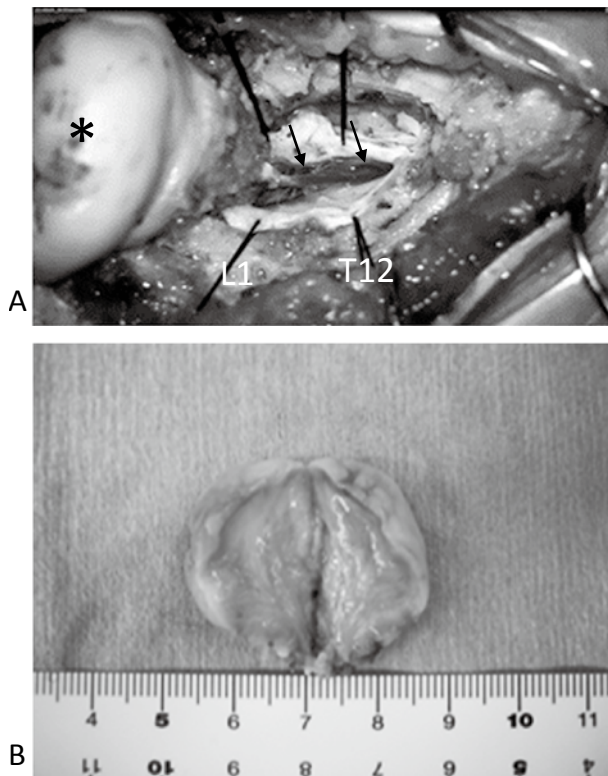

**Fig. 3**

A: Intraoperative photograph showing cutaneous mass (\*) connected to a vascular stalk that was continuous with intradural artery.  
 B: A photograph showing sectioned skin mass. The mass was elastic hard and solid.

tion. An elliptical incision was made around the neck of the cutaneous mass. The mass was elastic hard with a fibrous stalk extending from the mass to the dura mater. Durotomy disclosed an artery enclosed by the fibrous stalk in continuous intradural artery. The cutaneous mass and the stalk was

resected en-bloc after resecting the artery (Fig. 3). Intradural inspection revealed a split in a region of spinal cord without bony or dural septa which was left untouched.

The mass was composed of fibro-collagenous tissue with a cluster of meningotheial cells. Proliferated meningotheial cells were arranged in a whorl pattern with positive staining for epithelial membrane antigen. These findings indicated the histological character of meningioma (Fig. 4).

## DISCUSSION

### *Cutaneous meningioma and rudimentary meningocele*

Lopez et al classified cutaneous meningiomas into 3 types based on their etiologies<sup>4)</sup>. Type I is a congenital type, mostly found on the scalp and paravertebral regions, in which meningioma arise from ectopic meningotheial cells trapped in the dermis through developmental defects such as the failure of neural tube closure. Type II is ectopic meningioma found around the eyes, ears, nose and mouth and derived from the remnant arachnoid cells extending along cranial nerves. Type III is a meningioma extending to the skin directly from the intracranial or intraspinal primary lesions<sup>4,5)</sup>. The present case had a component of meningioma in the cutaneous mass of the thoracolumbar region. The mass had a vascular stalk connecting to the intraspinal content through the bifid laminae. The findings of the present case correspond with those seen in type I cutaneous meningioma.

Rudimentary meningoceles are a developmental anomaly characterized by a mass in the posterior midline along the cranio-spinal axis. According to Stone's review of 47 cases of rudimentary meningocele, 37 lesions were located on the head,



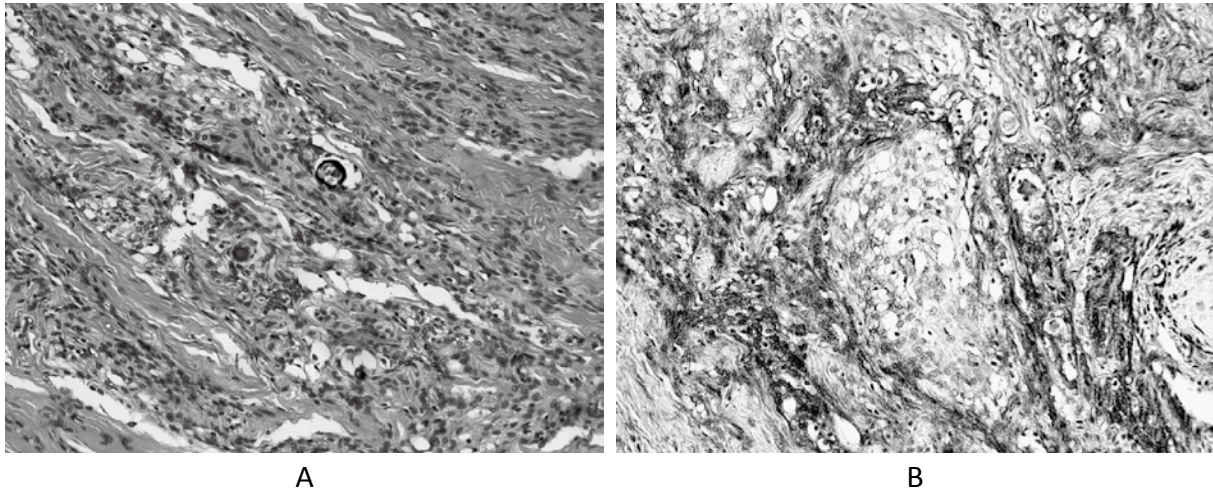

**Fig. 4.** Photomicrographs of the resected skin mass

A: Multiple nests of round and oval meningothelial cells with basophilic nuclei and dispersed chromatin, alongside psammoma bodies in fibrocollagenous matrix (HE,  $\times 200$ ).

B: Meningothelial cells revealed cytoplasmic and membrane positivity for epithelial membrane antigen (EMA,  $\times 200$ ).

**Table 1.** Summary of the past and present cases of meningioma in spinal rudimentary meningocele

Author	age	sex	spinal level	bifid lamina	neurological deficit	attachment of the cutaneous mass	histopathological findings
Zaaroor <sup>6)</sup>	13	F	lumbar	L4	none	dura	meningeal whorl formation, psammoma bodies, collagen bundles
Kaplan <sup>3)</sup>	11	F	cervical	C3-C4	hemiparesis hemihypoesthesia	dura	psammoma bodies, collagen bundles
Wang <sup>7)</sup>	21	F	cervical	C3	none	dura and spinal cord	meningeal whorl formation, psammoma bodies, collagen bundles
Present case	0	M	thoraco-lumbar	T12-L1	none	dura and spinal cord	meningeal whorl formation, psammoma bodies, collagen bundles

while 8 were found over the spine<sup>6)</sup>. The mass is composed of dense collagenous tissue and meningothelial elements. Rudimentary meningoceles may have a vascular or fibrous stalk connected to intracranial or intraspinal contents but no meningeal cyst containing the cerebrospinal fluid inside the mass<sup>2,7)</sup>. The word “rudimentary” implies that the meningeal space containing cerebrospinal fluid had already been obliterated when rudimentary meningocele was apparent after the birth<sup>2)</sup>.

A cluster of meningothelial cells within a cutaneous mass is named according to different perspectives: namely, cutaneous meningioma and rudimentary meningocele. From the clinician’s perspective, it may be referred to as cutaneous meningioma implying an ectopic meningeal tumor arising apart from the central nervous system<sup>5)</sup>. From the perspective of developmental biology, it may be referred to as rudimentary meningocele as these meningeal clusters are migrated meningeal cells embedded in the skin and derived probably from neural tube defects<sup>2)</sup>. Because of nomenclatural confusion regarding this rare condition, a variety of names other than cutaneous meningioma

and rudimentary meningocele have been proposed: hamartoma of the scalp, sequestered meningocele, acoelic meningeal hamartoma, and cutaneous heterotopic meningeal nodules<sup>2)</sup>. Strictly speaking, type I cutaneous meningioma is not a synonym for rudimentary meningocele because rudimentary meningoceles do not always have meningioma components. We, therefore, prefer to classify this case as a cutaneous meningioma in rudimentary meningocele.

With regard to meningiomas in spinal rudimentary meningoceles, we obtained 4 such cases including our own (Table 1)<sup>3,7,8)</sup>. Interestingly, 3 out of 4 cases underwent surgery after 10 years old even though a cutaneous mass had been noticed on their backs much earlier. All cases had bifid laminae beneath the cutaneous mass. Three cases had no neurological deficit and one was complicated by hemiparesis and hemihypoesthesia, probably due to scoliosis. Surgical findings disclosed that 2 cutaneous masses had attachments to the dura and 2 had fibrous attachments to the spinal cord. All surgeries were performed without additional neurological sequelae.

***Meningioma in the rudimentary meningocele: its significance as a viable tumor***

It has not been elucidated whether meningioma in the rudimentary meningocele actually behave as a viable and growing neoplasm. Since most of these lesions are resected early after the birth, a long-term history of meningioma in the cutaneous mass has rarely been reported. Brantsch et al reported a 33-year-old female presenting with a scalp nodule existing since birth<sup>1)</sup>. Her nodule exhibited painful growth after the delivery of the second child. Surgical exploration of the nodule showed subcutaneous meningioma with no evident connection to the intracranial contents. The authors concluded meningioma might have developed from meningotheial cells in a rudimentary meningocele. Wang et al reported a 21-year-old woman presenting with a gradually growing mass in the posterior cervical region<sup>7)</sup>. Preoperative neuroimaging studies showed a skin mass connecting to the intraspinal contents through the bifid C3 lamina. She underwent resection of the mass for cosmetic reasons. Histopathological findings of the resected mass showed clusters of meningocytes and a psammoma body. They concluded that this case was cutaneous meningioma growing in the rudimentary meningocele. These two reports may suggest that untreated meningioma in the rudimentary meningocele may grow and act as a true neoplasm. Early resection of the rudimentary meningocele might be justified even if it causes no neurological deficit.

**CONCLUSION**

The authors report a case of cutaneous meningioma in the rudimentary meningocele. Although the natural history of this disease is unclear, early surgical intervention seems to be justified because of its possible neoplastic nature and for cosmetic reasons.

(Received November 15, 2015)

(Accepted January 28, 2016)

**REFERENCES**

1. **Brantsch, K.D., Metzler, G., Maennlin, S. and Breuninger, H.** 2009. A meningioma of the scalp that might have developed from a rudimentary meningocele. *Clin. Exp. Dermatol.* **34**: e792-794.
2. **El Shabrawi-Caelen, L., White, W.L., Soyer, H.P., Kim, B.S., Frieden, I.J. and McCalmont, T.H.** 2001. Rudimentary meningocele: remnant of a neural tube defect? *Arch. Dermatol.* **137**: 45-50.
3. **Kaplan, M., Cobanoglu, B., Kilinc, A., Yildirim, H. and Taskin, Y.** 2008. Presence of a meningioma in a cervical myelomeningocele sac. *Acta Neurochir.* **150**: 1309-1310.
4. **Lopez, D.A., Silvers, D.N. and Helwig, E.B.** 1974. Cutaneous meningiomas--a clinicopathologic study. *Cancer* **34**: 728-744.
5. **Miedema, J.R. and Zedek, D.** 2012. Cutaneous meningioma. *Arch. Pathol. Lab. Med.* **136**: 208-211.
6. **Stone, M.S., Walker, P.S. and Kennard, C.D.** 1994. Rudimentary meningocele presenting with a scalp hair tuft. *Arch. Dermatol.* **130**: 775-777.
7. **Wang, H., Yu, W., Zhang, Z., Lu, Y. and Li, X.** 2013. Cervical rudimentary meningocele in adulthood. *J. Neurosurg. Spine.* **18**: 511-514.
8. **Zaaroor, M., Borovich, B., Bassan, L., Doron, Y. and Gruszkiewicz, J.** 1984. Primary cutaneous extravertebral meningioma. *J. Neurosurg.* **60**: 1097-1098.